Vertebral Column

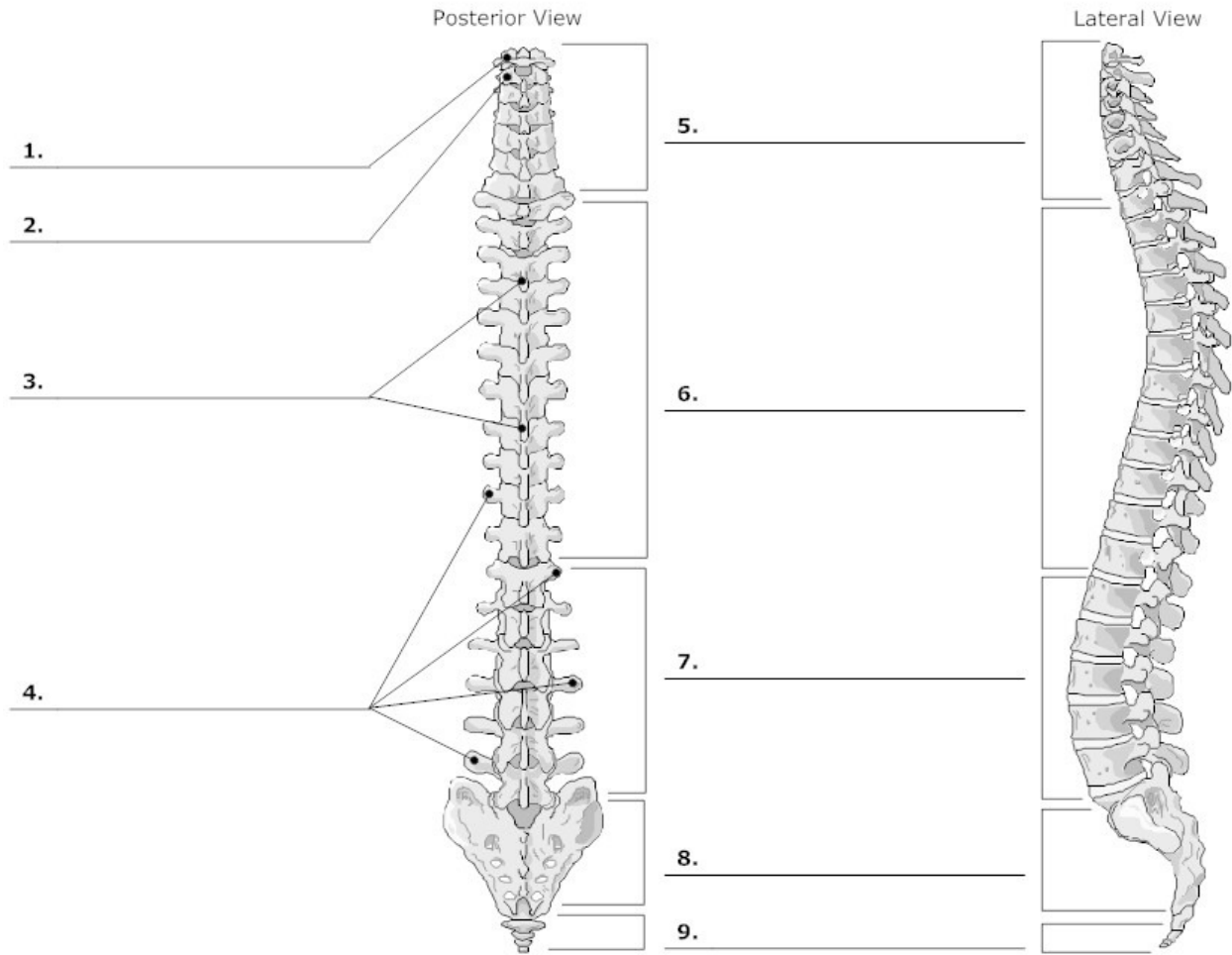

LifeART Collection Images Copyright © 1989-2001 by Lippincott Williams & Wilkins, Baltimore, MD

Vertebrae

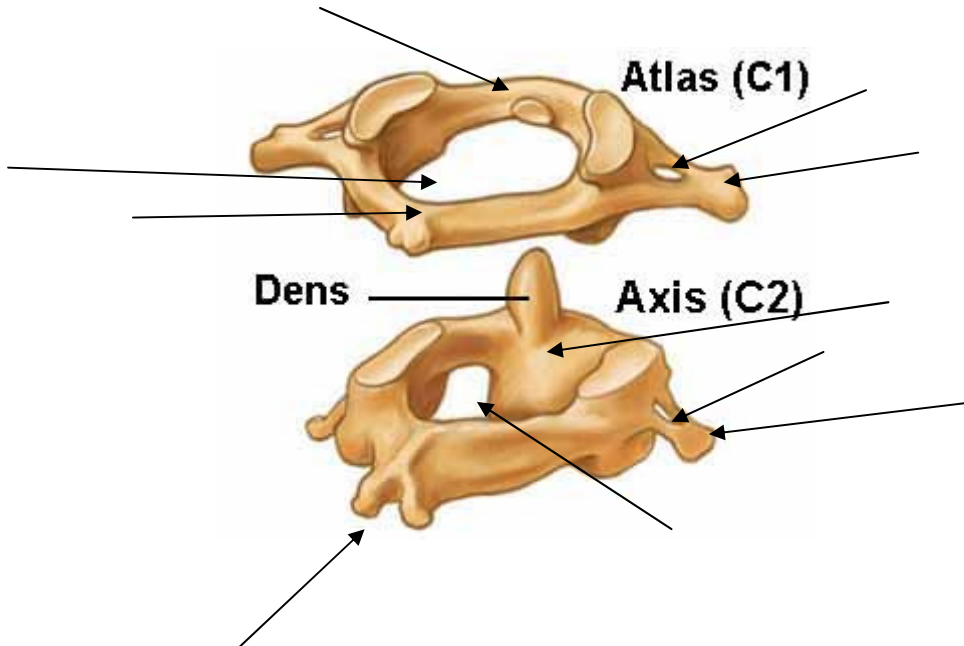

Thoracic Vertebrae

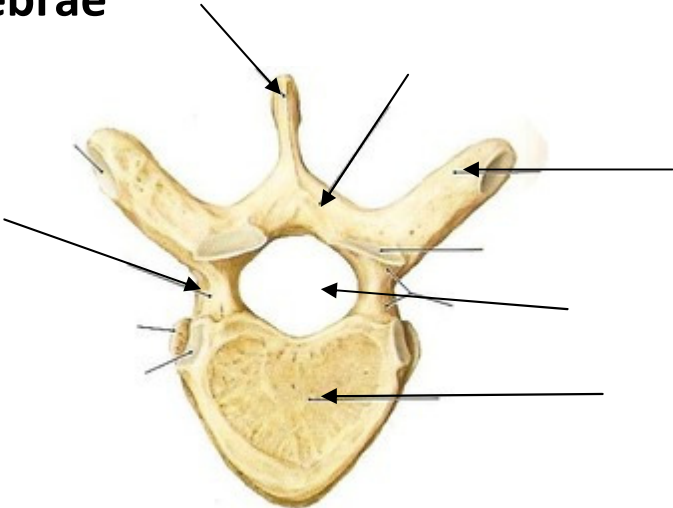

Rib





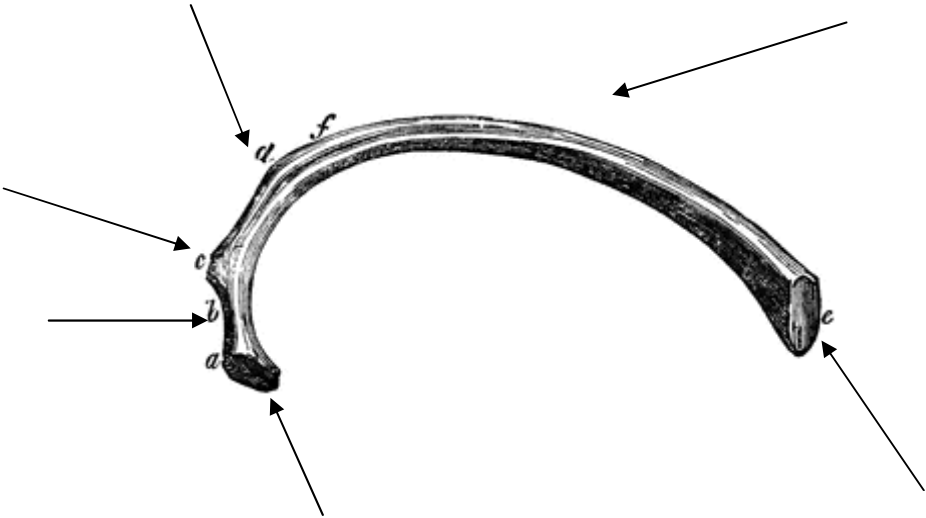

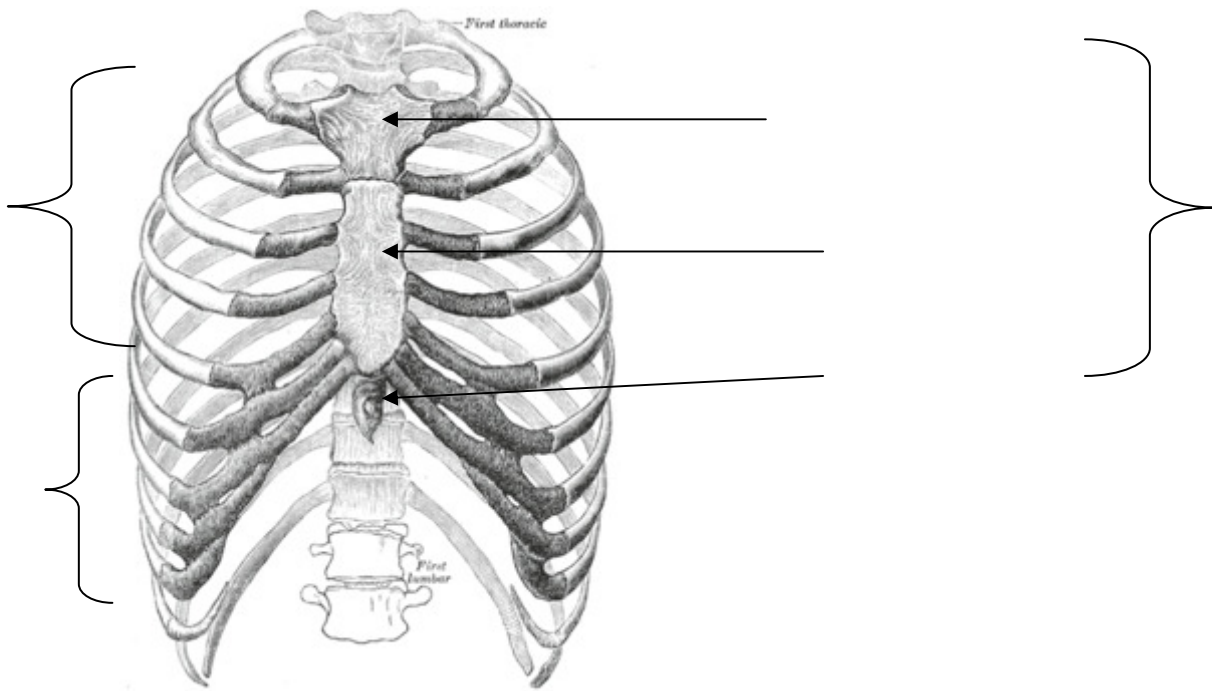

Hyoid Bone



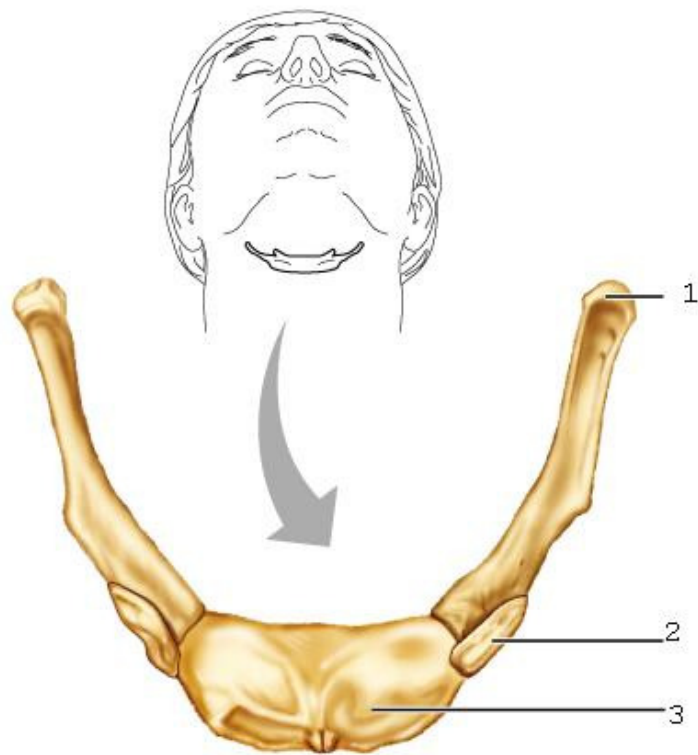

Sacrum

